

British Journal of Medicine & Medical Research 18(5): 1-4, 2016, Article no.BJMMR.28824 ISSN: 2231-0614, NLM ID: 101570965

SCIENCEDOMAIN

SCIENCEDOMAIN international

www.sciencedomain.org

An Unusual Case of Cerebral Nocardiosis Masquerading as Tuberculosis

Gupta Priyanka^{1*}, Sarma Smita¹, Sengupta Sharmila¹ and Gupta Neha²

¹Department of Microbiology, Medanta- The Medicity, Gurgaon, India. ²Department of Infectious Diseases, Medanta- The Medicity, Gurgaon, India.

Authors' contributions

This work was carried out in collaboration between all authors. Authors GP, S. Smita, S. Sharmila and GN participated in concept, design and data analysis/interpretation. Authors GP and S. Smita conducted the literature search and created the manuscript which involved critical writing and revision of the content. All authors read and approved the final version of the manuscript.

Article Information

DOI: 10.9734/BJMMR/2016/28824

Editor(s)

(1) Vijay K. Sharma, Division of Neurology, Yong Loo Lin School of Medicine, National University of Singapore, National University Hospital, Singapore.

Reviewers:

(1) J. M. van den Berg, Emma Children's Hospital / Academic Medical Centre (AMC), University of Amsterdam, The

(2) Amit Sharma, Sir Ganga Ram Hospital, New Delhi, India.

(3) Akashdeep Singh, Dayanand Medical College and Hospital, Ludhiana, India.
(4) Anonymous, Nizam's Institute of Medical Sciences, Hyderabad, India.

(5) Jacopo Monticelli, Azienda Sanitaria Universitaria Integrata di Trieste, Trieste, Italy. Complete Peer review History: http://www.sciencedomain.org/review-history/16633

Case Report

Received 8th August 2016 Accepted 27th September 2016 Published 22nd October 2016

ABSTRACT

This is a report of a unique case of cerebral nocardiosis in an immunocompetent host who was initially diagnosed with extra pulmonary tuberculosis not responding to 1st line anti tubercular treatment (ATT). The deteriorating abscess required multiple drainage procedures before the correct diagnosis was clinched by microbiological analysis. Cerebral nocardiosis is a rare entity, typically occurs in immunocompromised host and is associated with poor prognosis. As it can be easily confused with tuberculosis, a high index of clinical suspicion and supporting microbiological evidence is essential for the correct diagnosis.

Keywords: Cerebral nocardiosis; tuberculosis; modified ziehl neelsen (ZN) stain.

Key Messages: Cerebral nocardiosis is a fatal condition and can be confused with tuberculosis. Poor prognosis can be improved by correct and timely diagnosis. A strong clinical suspicion and confirmation by specific microbiological techniques such as special stains and culture, along with newer molecular methods are pivotal in the diagnosis and favorable outcome.

1. INTRODUCTION

Cerebral nocardiosis is regarded as a serious opportunistic infection [1]. It is a rare cause of intracranial abscess, but is associated with a high mortality rate (31%) which is considerably greater than the other causes (<10%) [2]. In the Indian scenario, the information on prevalence of Nocardia spp. infections is limited to a few case reports/series and majority of these refer to pulmonary, cutaneous or disseminated nocardiosis [3]. Although Infections caused by Nocardia spp. are not infrequent but it is challenging for the clinicians as it can be easily confused with tuberculosis which is endemic in India. A high index of clinical suspicion is required for the correct and timely diagnosis as laboratory work-up requires specific stains and growth requirements for the culture. This is a report of a unique case of cerebral nocardiosis in an immunocompetent male from North India.

2. CASE HISTORY

A 49 year old male undergoing antitubercular treatment (ATT) for cerebral abscess, developed a progressive frontal scalp swelling 8 days ago. It was tender and tense on palpation. The patient was afebrile and other vitals were within normal limits. Glasgow coma scale (GCS) was 15/15 with intact high mental functions and no evidence of cranial nerve palsy, meningism or any focal neurological deficit.

The patient who was otherwise in usual state of health had developed dvspnoea and haemoptysis around six months Radiological investigations conducted in another hospital at that time revealed a solitary pulmonary lymphnode. Bronchoscopy performed but he developed pneumothorax for which a chest tube was inserted. A month later, the patient was diagnosed with pneumonitis and was managed with prednisolone 10 mg for 15 days and amoxicillin / clavulanic acid for 7 days.

After an asymptomatic period of a month, he developed partial seizure with left sided facial deviation and dysarthria. Magnetic resonance imaging (MRI) of the brain revealed ring enhancing lesions in the right frontal area which was suggestive of an abscess. Surgical excision

was performed and a diagnosis of tuberculosis was made based on Ziehl Neelsen (ZN) smear positivity of the pus. First line ATT was initiated. Three weeks after the surgery, patient developed new complaints of severe headache. Imaging revealed an increase in the size of the abscess. A redo surgical drainage of the abscess was performed and ATT continued.

He presented in our hospital with a swelling on his frontal scalp region after being asymptomatic for almost 2 months. MRI of the brain with contrast revealed evidence of postoperative changes in the right frontal region with signs of liquefaction and abscess formation in right frontoparietal location. There was significant perilesional edema and mass effect causing effacement of the right lateral and third ventricles with midline shift towards the contralateral side. Superolateral extension of the lesion was observed reaching superficially up to the cortical margin with evidence of adjacent meningeal enhancement. The morphology of the lesion suggested possibility of tubercular etiology.

Based on history of non-responsiveness to treatment with 1st line ATT for last 4 months, 2nd line ATT was initiated and right frontoparietal craniectomy with abscess excision was done. The pus specimen was found to be smear negative by ZN and Grams stain. Aerobic culture of the drained pus was sterile after 48 hours.

The sample was processed for acid fast bacilli (AFB) culture (MGIT). ZN stain of the smear made from the concentrated sample pellet after decontamination revealed weakly acid fast branching filamentous structures (Fig. Modified ZN stain was performed with 1% sulfuric acid which showed acid fast filamentous branching bacilli consistent with nocardioforms (Fig. 2). AFB culture remained sterile after 6 weeks of incubation, probably because the patient was initiated on 2nd line ATT comprising amikacin, moxifloxacin, linezolid clofazimine (all of which have anti-nocardia activity). GeneXpert for tuberculosis came out to be negative for Mycobacterium tuberculosis complex. Histopathological examination of the tissue gave a differential diagnosis autoimmune encephalitis.

Based on the positive smear microscopy report by the modified ZN method, the patient was empirically initiated trimethoprim/ on (TMP/SMX) sulfamethoxazole (TMP -15 mg/kg/day and SMX 75 mg/kg/day) and amikacin (7.5 mg/kg q12h). Rest of the ATT was discontinued. At six weeks follow up, patient had improved symptomatically and was advised to treatment with TMP/SMX amoxicillin/ clavulanic acid (875 mg twice daily) till the next follow up after 1 month.

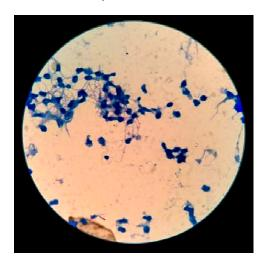

Fig. 1. ZN stain showing partially acid fast branching filamentous bacilli

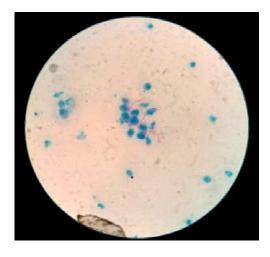

Fig. 2. Modified ZN stain showing acid fast filamentous branching bacilli consistent with nocardioforms

His past medical history revealed pulmonary sarcoidosis for which he was treated 10 years back. He was a diagnosed case of diabetes mellitus on oral hypoglycemic agents for the last 4 years. His blood sugar level was under control and he was not on any other medication.

3. DISCUSSION

Nocardiosis is typically regarded as an opportunistic infection in immunocompromised However reports of infection in hosts. immunocompetent host can also be found in the literature [1]. It can affect organs like lungs, brain, lymphatic system or can cause disseminated infections. Its tendency aerosolize makes respiratory infections as the most common manifestation accounting for more than two thirds of the occurrence of cases [4]. nocardiosis Pulmonary can mimic exacerbation of an underlying lung disease like chronic obstructive pulmonary disease and pulmonary sarcoidosis [5]. The onset can be acute, subacute or chronic with non-specific symptoms. Majority of Nocardia spp. infections are usually a consequence of primary pulmonary nocardiosis [6].

Nocardia spp. bears tropism for neural tissue and can manifest as cerebral nocardiosis which accounts for 2% of all cerebral abscesses [3]. The hallmark of CNS nocardiosis is formation of a parenchymal abscess that can occur in any region of the brain and can present with nonspecific symptoms like fever, seizures and focal neurological deficit. Risk factors like mitotic pathology and immune-suppression are known predisposing factors [3,7,2]. In immunecompetent host, cerebral nocardiosis can present as a mass lesion and are erroneously diagnosed as primary tumor or metastatic lesion [7,8]. The diagnosis can also be confused with cerebral abscess due to other microbial causes like bacterial, tubercular, mycotic or parasitic, all of which can present as a ring enhancing lesion on imaging [9]. This results in consequent delay in both surgical excision as well as institution of appropriate antibiotic therapy. Isolation and identification of the causative organism forms the backbone of the definitive diagnosis, which is most successful after invasive sampling of the pus and the abscess wall of the lesion [10].

In this case, the illness started as a sudden onset dyspnea and haemoptysis followed by pneumonitis for which steroids were started. Pulmonary *Nocardia* spp. infection can manifest as acute, subacute or chronic pneumonitis [4] which raises a strong suspicion of primary

pulmonary manifestation in this patient, despite no evidence. This may be attributed to difficulties associated with diagnosis of pulmonary nocardiosis like lack of specific signs, lack of suspicion, slow growth and special requirements for the isolation of the *Nocardia* spp. due to rapid growth of commensals in the respiratory sample.

Nocardial brain abscess carries a higher morbidity and mortality (30%) as compared to other bacterial causes (10%) [3]. Mortality varies with immune status and the character of the abscess [8]. Multiple modalities have been in practice for the management of cerebral nocardiosis. Synergetic combination TMP/SMX is the treatment of choice often requiring prolonged therapy from 6 weeks to 1 year. Craniotomy and excision carries better prognosis in terms of reduced mortality (24%) as compared to non-operative antimicrobial therapy (30%) and aspiration alone (50%) [8]. Combination therapy with total of excision the abscess followed administration of appropriate antimicrobial therapy is known to result in complete resolution [2].

4. CONCLUSION

Cerebral nocardiosis is a fatal condition and can be confused with tuberculosis. Cases of tubercular abscess not responding to ATT should be reviewed with high index of clinical suspicion to rule out nocardiosis. Microbiological methods like smear microscopy, culture for species identification and in vitro susceptibility testing play a pivotal role in the definitive diagnosis and the appropriate management of antibiotic therapy.

CONSENT

It is not applicable.

ETHICAL APPROVAL

It is not applicable.

COMPETING INTERESTS

Authors have declared that no competing interests exist.

REFERENCES

- Sorrell TC, Mitchell DH, Iredell JR, Chen SC-A. Nocardia species. In: Principles and practice of infectious diseases, 7, Mandell GL, Bennett JE, Dolin R (Eds), Churchill Livingstone Elsevier, Philadelphia. 2010; 3199.
- Lin YJ, Yang KY, Ho JT, Lee TC, Wang HC, Su FW. Nocardial brain abscess. J Clin Neurosci. 2010;17:250–253.
- Kennedy KJ, Chung KH, Bowden FJ, Mews PJ, Pik JH, Fuller JW, et al. A cluster of nocardial brain abscesses. Surg Neurol. 2007;68:43–49.
- 4. Lederman ER, Crum NF. A case series and focused review of nocardiosis: Clinical and microbiologic aspects. Medicine (Baltimore). 2004;83:300-313.
- Zuk J, Bazan-Socha S, Zarychta J, et al. Disseminated nocardiosis mimicking exacer-bation of pulmonary sarcoidosis. Sarcoidosis Vasc Diffuse Lung Dis. 2013; 30:65-69.
- McNeil MM, Brown JM. The medically important aerobic actinomycetes: Epidemiology and microbiology. Clin Microbiol Rev. 1994;7(3):357-417.
- Beaman BL, Beaman L. Nocardia species: Host-parasite relationships. Clin Microbiol Rev. 1994;7:213-264.
- Mamelak AN, Obana WG, Flaherty JF, Rosenblum ML. Nocardial brain abscess: Treatment strategies and factors influencing outcome. Neurosurgery. 1994; 35:622-631.
- 9. Garg RK, Sinha MK. Multiple ringenhancing lesions of the brain. J Postgrad Med. 2010;56:307-316.
- Braga M, Beretta S, Farina C, Pederzoli M, Repaci M, Casati G, et al. Medical treatment for nocardial brain abscesses case report. J Neurol. 2005;252:1120–1121.

© 2016 Priyanka et al.; This is an Open Access article distributed under the terms of the Creative Commons Attribution License (http://creativecommons.org/licenses/by/4.0), which permits unrestricted use, distribution, and reproduction in any medium, provided the original work is properly cited.

Peer-review history:
The peer review history for this paper can be accessed here:
http://sciencedomain.org/review-history/16633