



# Chondroblastic Osteosarcoma of the Mandible: An Uncommon Site for Osteosarcoma

Walter Lim Yung Chwen <sup>a\*</sup>, Asmah Hanim Bt Hamdan <sup>b</sup>,  
Nurul Aifa Binti Zahari <sup>c</sup>, Intan Bazilah Binti Abu Bakar <sup>d</sup>  
and Azwan Halim Abdul Wahab <sup>a,e</sup>

<sup>a</sup> Department of ORL-HNS, Sultan Ahmad Shah Medical Centre @ IIUM, Jalan Sultan Haji Ahmad Shah, 25200 Kuantan, Pahang, Malaysia.

<sup>b</sup> Department of Pathology, Kulliyah of Medicine, International Islamic University Malaysia, Jalan Sultan Ahmad Shah, 25200 Kuantan, Pahang, Malaysia.

<sup>c</sup> Department of Radiology, Sultan Ahmad Shah Medical Centre @ IIUM, Jalan Sultan Haji Ahmad Shah, 25200 Kuantan, Pahang, Malaysia.

<sup>d</sup> Department of Radiology, Kulliyah of Medicine, International Islamic University Malaysia, Jalan Sultan Ahmad Shah, 25200 Kuantan, Pahang, Malaysia.

<sup>e</sup> Department of ORL-HNS, Kulliyah of Medicine, International Islamic University Malaysia, Jalan Sultan Ahmad Shah, 25200 Kuantan, Pahang, Malaysia.

## Authors' contributions

This work was carried out in collaboration among all authors. Author WLYC clerked and examined this patient and wrote this manuscript. Author AHAW proof read this manuscript and perform surgery for this patient. Author AHBH performed and interpreted the result of her histopathological specimen while authors NABZ and IBBAB interpret her computer tomography film. All authors read and approved the final manuscript.

## Article Information

DOI: <https://doi.org/10.9734/jcti/2024/v14i4274>

## Open Peer Review History:

This journal follows the Advanced Open Peer Review policy. Identity of the Reviewers, Editor(s) and additional Reviewers, peer review comments, different versions of the manuscript, comments of the editors, etc are available here: <https://www.sdiarticle5.com/review-history/126678>

Case Report

Received: 06/09/2024

Accepted: 09/11/2024

Published: 14/11/2024

\*Corresponding author: Email: [dragonite\\_1234@hotmail.com](mailto:dragonite_1234@hotmail.com);

**Cite as:** Chwen, Walter Lim Yung, Asmah Hanim Bt Hamdan, Nurul Aifa Binti Zahari, Intan Bazilah Binti Abu Bakar, and Azwan Halim Abdul Wahab. 2024. "Chondroblastic Osteosarcoma of the Mandible: An Uncommon Site for Osteosarcoma". *Journal of Cancer and Tumor International* 14 (4):126-33. <https://doi.org/10.9734/jcti/2024/v14i4274>.

## ABSTRACT

Osteosarcoma is one of the most common types of malignant bone tumors, typically involving long bones such as the femur, tibia, and humerus. However, osteosarcomas occurring in the jaws are exceptionally rare, accounting for approximately 7% of all osteosarcoma cases and just 1% of malignancies in the head and neck region. This type of tumor usually affects individuals in their second and third decades of life. The subtypes of osteosarcoma include osteoblastic, chondroblastic, fibroblastic, small cell, and epithelioid. Chondroblastic osteosarcoma is associated with a poor prognosis, marked by a high recurrence rate, metastatic potential, and poor long-term survival outcomes.

Here, we present the case of a 65-year-old woman with a painless swelling over the left cheek for 1 year, which significantly increased in size over the past 3 months, accompanied by trismus, reduced oral intake, and weight loss. Examination revealed a non-tender, hard swelling on the left cheek measuring 20x20cm, with prominent dilated veins. The left external auditory canal was collapsed due to the mass effect. Histopathological examination resulted as chondroblastic osteosarcoma of the left mandible. Computer tomography showed a large lobulated enhancing mass occupying the left cheek, associated with bone erosion and an aggressive periosteal reaction resembling a 'sunburst' pattern involving the ramus extending to the angle of the left mandible. The patient undergone open tracheostomy, left temporary tarsorrhaphy, wide local excision of tumor, left hemimandibulectomy, left partial maxillectomy and anterolateral thigh free flap reconstruction as patient unable to tolerate neoadjuvant chemotherapy.

**Keywords:** *Chondroblastic osteosarcoma; sunburst appearance; partial maxillectomy; hemimandibulectomy.*

## ABBREVIATIONS

*CT* : Computer tomography

*MRI* : Magnetic resonance imaging

## 1. INTRODUCTION

Osteosarcoma is a type of malignancy where the tumor cells form the osteoid or bone directly. Long bone such as femur, tibia and humerus are the most common site for this type of primary tumor [1]. Jaw osteosarcoma is extremely rare where it only comprises 6-7% of osteosarcoma and less than 1% of all head and neck malignancies [2-5]. Jaw osteosarcoma usually confined to the ramus and angle of mandible. The manifestation of jaw osteosarcoma usually presented as facial swelling, pain, paresthesia and loose teeth [3]. World Health Organization defined chondroblastic osteosarcoma as a histological entity which consisted the presence of chondroid matrix as well as nonchondroid component such as bone matrix [4]. This is the most common histological type of osteosarcoma [4]. Due to the rarity of jaw osteosarcoma, we report a case of lady with extensive chondroblastic osteosarcoma over her left jaw.

## 2. CASE PRESENTATION

A 65-year-old woman, with no underlying comorbidities, presented with a painless swelling

over the left cheek for 1 year, which significantly increased in size over the past 3 months, accompanied by limited mouth opening, reduced oral intake, and weight loss. There was no other swelling on the body.

Examination revealed a non-tender, hard swelling on the left cheek measuring 20x20cm, with prominent dilated veins. The left external auditory canal was collapsed due to the mass effect. There was delay in getting proper treatment as the initially histological result from other medical centre showed inconclusive, patient decided to wait and self-monitor and only seek treatment again when the swelling suddenly increase in size for the past 3 months. Fine needle aspiration for cytology unable to yield satisfied result.

Diagnosis of chondroblastic osteosarcoma of the left mandible only able to obtain by a Trucut biopsy. Computer tomography showed a large lobulated enhancing mass occupying the left cheek, associated with bone erosion over the lateral wall of the left maxillary sinus, left pterygoid bones, and left zygomatic arch, and an aggressive periosteal reaction resembling a 'sunburst' pattern involving the ramus extending to the angle of the left mandible.

The patient was scheduled for neoadjuvant chemotherapy for 3 cycles with Doxorubicin and Ifosfamide. However, patient unable to complete

the given oncological treatment due to unable to tolerate the effect of chemotherapy. The patient undergone open tracheostomy, left temporary tarsorrhaphy, wide local excision of tumor, left

hemimandibulectomy, left partial maxillectomy and anterolateral thigh free flap reconstruction. The operation was combined with Plastic surgery team.



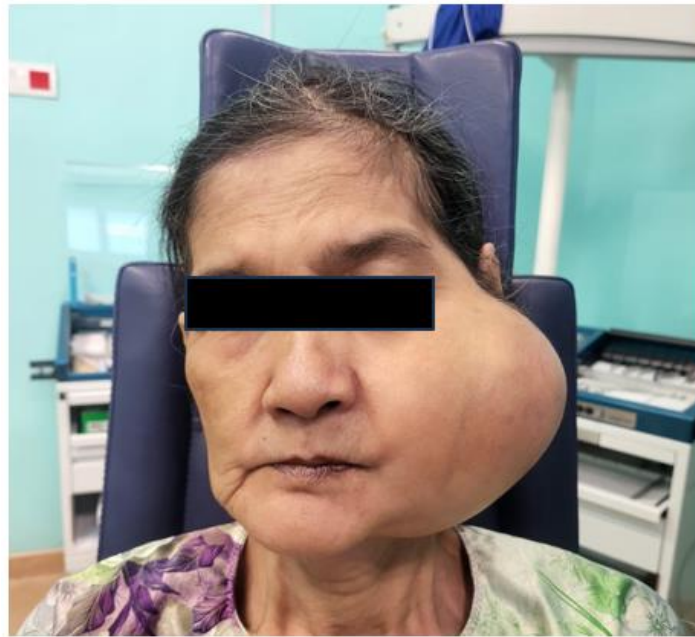

**Fig. 1. Patient's left cheek swelling with dilated vessels seen**



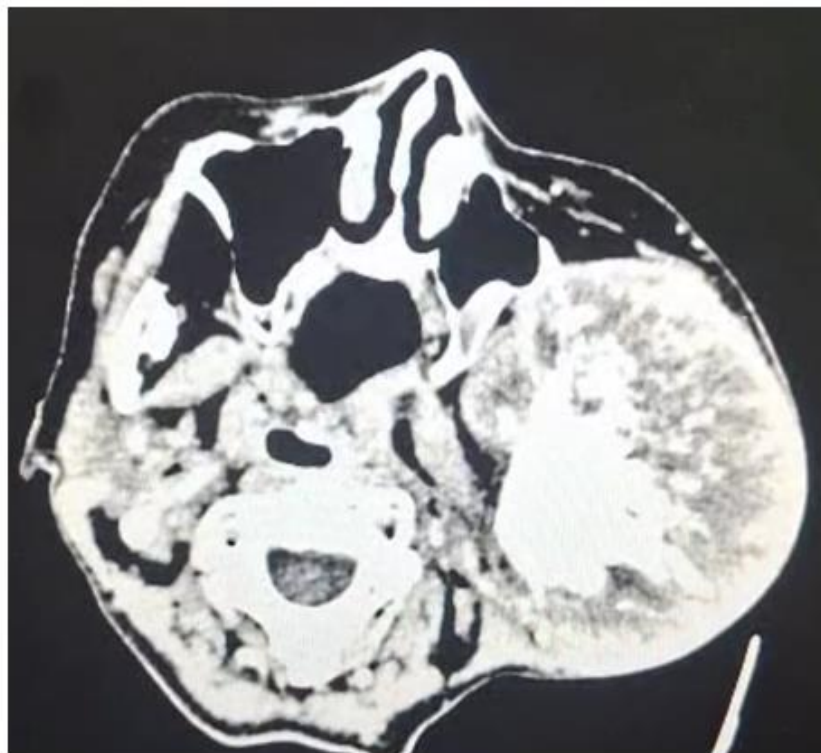

**Fig. 2. Computer tomography showed Sun burst appearance involving the ramus and extending to the angle of left mandible**



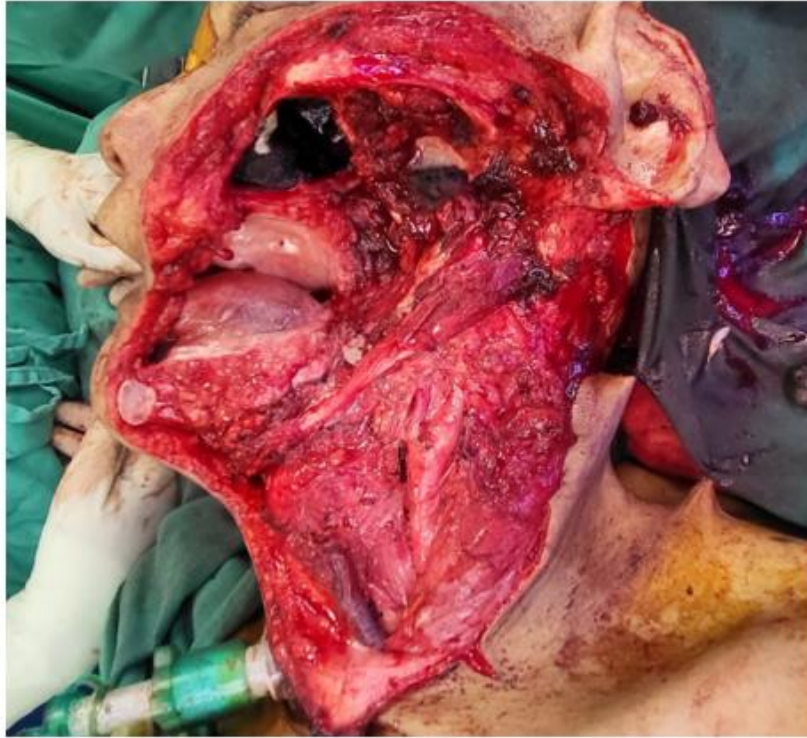

**Fig. 3.** The patient underwent open tracheostomy, left temporary tarsorrhaphy, wide local excision of the tumor, left hemimandibulectomy, left partial maxillectomy, and anterolateral thigh free flap reconstruction



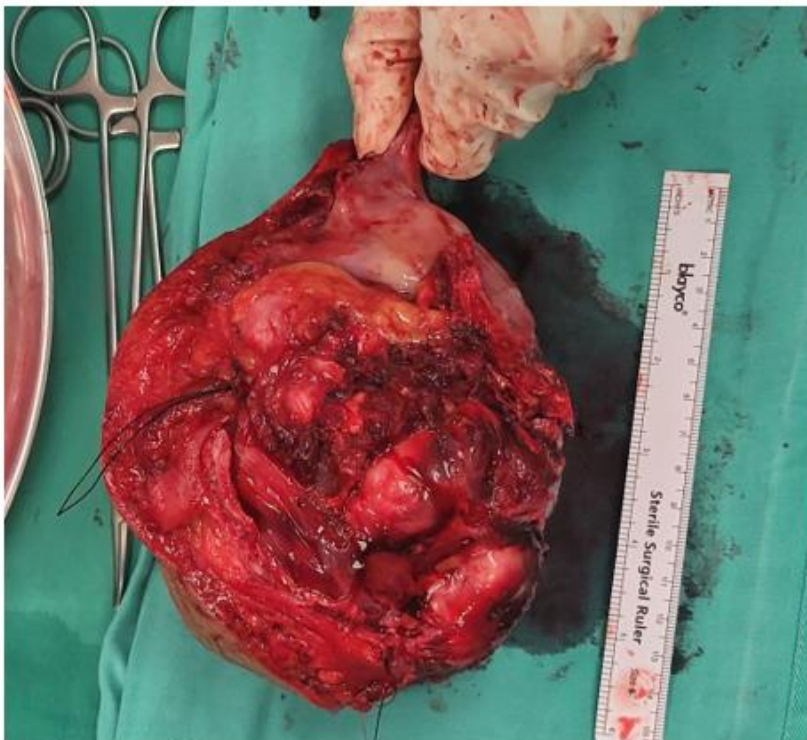

**Fig. 4.** Large hard mass over left mandible with histopathology examination resulted as chondroblastic osteosarcoma



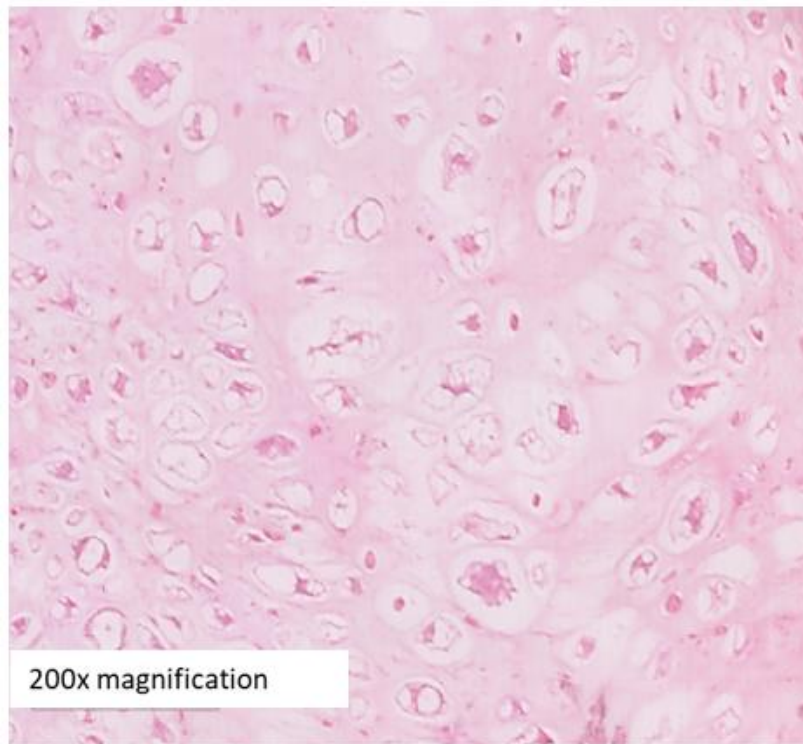

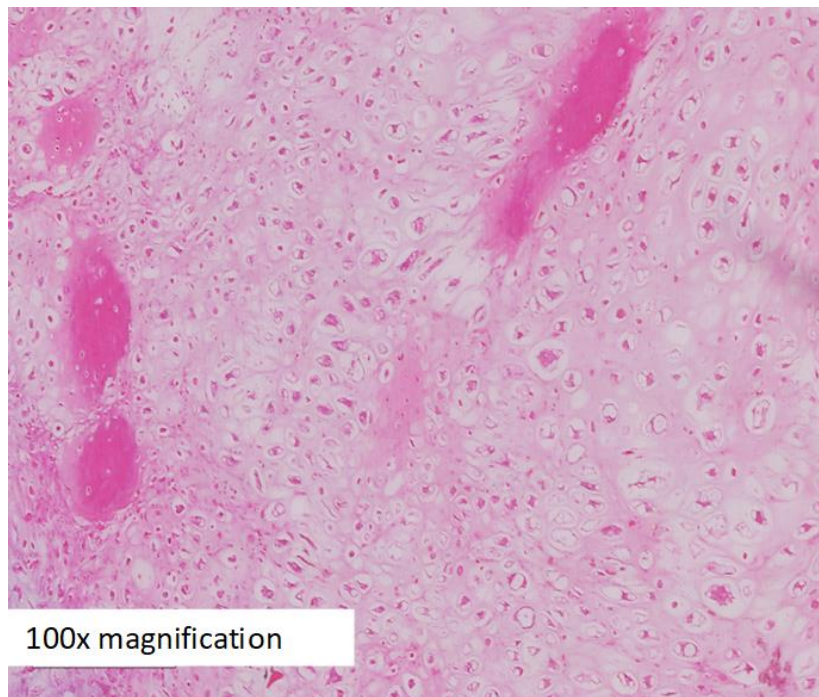

**Fig. 5. HPE showed pleomorphic and bizarre tumor cells with osteoid formation in background (hematoxylin and eosin stain). Additionally, a chondroid matrix was identified in focal areas**

Intraoperative finding showed a large hard mass arising from left mandible and superiorly extended till base of skull and laterally extended

until the lower part of zygoma and inferiorly extended till the level of hyoid bone. Anteriorly, the tumor extended till the skin over maxilla

region, posteriorly extended till the posterior wall of maxilla and mastoid tip. Medially, the tumor abutting the buccal mucosa, extending superiorly to lateral wall of maxilla sparing the retromolar trigone. Left facial nerve was sacrificed and left submandibular gland was removed en bloc as the gland adhered to the mass. The operation was uneventful. Patient managed to discharge home after 18 days of hospitalization. The patient was subsequently referred to the oncology team for further radiotherapy due to a close tumor margin (1mm). She sustained left facial nerve palsy post-operation. Otherwise, her wound healed well, and no new swellings were observed during her follow-up 3 months later.

### 3. DISCUSSION

Osteosarcomas are defined as intramedullary high grade osteoid producing sarcomas and long bones such as tibia and femur are usually the common sites for osteosarcoma [1]. Osteosarcomas of jaw are often rare and consist only 1% of all head and neck malignancies cases. Osteosarcomas are more common in male population and happens during patient's thirties to forties [2-6]. However, this patient presented with cheek swelling at old age of sixties. It has higher mortality in view of its locally advanced disease as compare to osteosarcoma over the extremities which affect more on younger populations [7]. Mandible has slightly more common site for osteosarcoma as compare to maxilla [4] and similar in this case.

Predisposes factors for osteosarcoma are Paget disease, fibrous dysplasia and ionizing radiation [3,4]. However, in this case, the patient didn't have any predispose factors as mentioned above. The most common complaint for patient with osteosarcoma of jaw is oral swelling [3]. On the contrary, patient initial presentation is cheek swelling instead of oral swelling. Other manifestations include oral ulcer, pain, lip numbness, loosening of tooth, and/or separation of the teeth [3,5]. This patient didn't present the typical presentation of osteosarcoma of jaw.

CT and MRI are commonly used in diagnosing osteosarcoma by identifying the morphological alterations of tumor, assessing the extent of the tumor and its invasion toward adjacent structure [3,5]. Osteosarcoma can present with Garrington sign and Sunburst appearance radiologically. Garrington sign is widening of periodontal space around affected teeth while sunburst appearance is due to radiating mineralized tumor spiculae in

tumor [2-4]. Sunburst appearance was seen in this case.

It is always challenging for pathologist to differentiate chondroblastic osteosarcoma from chondrosarcoma [3,6]. However, the presence of osteoid matrix formation in the tumor able to rule out chondrosarcoma [2,8]. The tumor site for chondrosarcoma rarely appears in the jaw bone, although chondrosarcoma has a better prognosis as compare to osteosarcoma [8].

The prognosis of osteosarcoma in the adult population depends on several independent factors, such as age, primary site, tumor size, grade, AJCC stage, and surgery [9]. The only factor that points toward a good prognosis in this patient is early surgery to completely remove the tumor.

According to the Enneking system (Musculoskeletal Tumor Society staging), this patient is classified as Stage III osteosarcoma. The osteosarcoma is high-grade, as indicated by the histopathological examination, and it has involved the extracompartmental region and metastasized to the lungs at the time of diagnosis. According to the AJCC staging system, this patient is classified as Stage IVA [10,11].

The mainstay of treatment is adequate surgical resection and complement with post op radiotherapy [4]. Given the complexity of the human skull, including the blood vessels and branches of cranial nerves, performing a complete surgical resection with tumor-free margins poses a challenge for the surgeon. On the other hand, neoadjuvant chemotherapy aid in shrink the tumor size and facilitate the surgery later [2,4]. In this case, neoadjuvant chemotherapy was not effective for her as the tumor remain the same the size despite already given 2 cycle of chemotherapy and she had to default due to unable to tolerate the side effect of chemotherapy.

Amplifications of MDM2 and VEGFA, as well as deletions or loss of heterozygosity in TP53, RB1, CDKN2A/B, CDKN2AP14ARF, and CDKN2AP16INK4A, have been reported in osteosarcoma [12]. Genetic testing may provide valuable insights into prognosis, potential therapeutic targets, and treatment response. Genetic analysis should be performed for the patient and their next of kin.

#### 4. CONCLUSION

Besides sinonasal malignancies, lymphomas, or parotid tumors, a mass over the cheek region can be one of the manifestations of osteosarcoma. Adequate surgical resection remains the most important step in treating osteosarcoma of the jaw. Public awareness of tumor growth and cancer screening is important, as it allows patients to detect tumors early and receive proper treatment before the condition worsens. This will definitely increase patients' chances of survival.

#### ETHICAL APPROVAL

As per international standards or university standards written ethical approval has been collected and preserved by the author(s).

#### CONSENT

As per international standards or university standards, patient(s) written consent has been collected and preserved by the author(s).

#### DISCLAIMER (ARTIFICIAL INTELLIGENCE)

Author(s) hereby declare that generative AI technologies such as Large Language Models, etc have been used during writing or editing of manuscripts. This explanation will include the name, version, model, and source of the generative AI technology and as well as all input prompts provided to the generative AI technology.

Details of the AI usage are given below:

1. OpenAI. (2024). ChatGPT (GPT-4) [Large language model]. OpenAI. <https://www.openai.com/chatgpt>

#### ACKNOWLEDGEMENTS

The author would like to thank all the staff including nursing and plastic reconstruction surgery team that involved in managing this patient and provide their kind assistance.

#### COMPETING INTERESTS

Authors have declared that no competing interests exist.

#### REFERENCES

1. Bhardwaj N, Bachhal V, Saikia UN. Chondroblastic osteosarcoma. Autopsy Case Rep. 2024;13:e2023466. Available:<https://doi.org/10.4322/acr.2023.466>
2. Oliveira L, Cunha JL, Bezerra B, Melo M, da Fonte J, Jr R. Chondroblastic osteosarcoma of the mandible: Case report. J Bras Patol Med Lab. 2018;54. Available:<https://doi.org/10.5935/1676-2444.20180021>
3. Hasen YM, Tawel H, Alreeshi KM, Khalifa O, Furjani JM. Mandibular chondroblastic osteosarcoma: A case report. Cureus. 2024;16(2):e53713. Available:<https://doi.org/10.7759/cureus.53713>
4. Mamachan P, Dang V, Bharadwaj NS, DeSilva N, Kant P. Chondroblastic osteosarcoma: A case report and review of literature. Clin Case Rep. 2019;8(11):2097–2102. Available:<https://doi.org/10.1002/ccr3.1761>
5. Mirmohammad SH, Karimi A, Derakhshan S, Aminishakib P, Parchami K. Conventional osteosarcoma of the mandible: Report of a rare case. Clin Case Rep. 2021;9(9):e04843. Available:<https://doi.org/10.1002/ccr3.4843>
6. Boussouni S, Touré G. Chondroblastic osteosarcoma of the mandible in a patient on risedronate: a rare case of neoadjuvant chemotherapy failure. Cureus. 2021;13(11):e19929. Available:<https://doi.org/10.7759/cureus.19929>
7. Ahmad I, Bhatt CP, Bashir I, Rathour S. High-grade osteosarcoma of the mandible: A rare tumor successfully treated with surgery and image-guided volumetric modulated arc therapy. BMJ Case Rep. 2018;2018. Available:<https://doi.org/10.1136/bcr-2018-226516>
8. Bajpai M, Pardhe N. Chondroblastic osteosarcoma: the wolf in sheep's clothing. Cukurova Med J. 2018;43(3):761–762. Available:<https://doi.org/10.17826/cumj.397502>
9. Deng G, Chen P. Characteristics and prognostic factors of adult patients with osteosarcoma from the SEER database. Medicine. 2023;102(37):e33653. Available:<https://doi.org/10.1097/MD.00000000000033653>

10. American Cancer Society. Staging osteosarcoma. American Cancer Society. Available: <https://www.cancer.org/cancer/types/osteosarcoma/detection-diagnosis-staging/staging.html#:~:text=Musculoskeletal%20Tumor%20Society%20%28MSTS%29%20staging%20system%20A%20system,based%20on%20how%20it%20looks%20under%20the%20microscope>
11. Gorlick R. Osteosarcoma: A review of diagnosis, management, and treatment strategies. *Hematol Oncol Clin North Am.* 2010 Oct. Available: <https://www.hematologyandoncology.net/archives/october-2010/osteosarcoma-a-review-of-diagnosis-management-and-treatment-strategies/>
12. Suehara Y, Alex D, Bowman AS, Middha S, Zehir A, Chakravarty D, et al. Clinical genomic sequencing of pediatric and adult osteosarcoma reveals distinct molecular subsets with potentially targetable alterations. *Clin Cancer Res.* 2019;25(3): 1168–1178. Available: <https://doi.org/10.1158/1078-0432.CCR-18-4032>

**Disclaimer/Publisher's Note:** The statements, opinions and data contained in all publications are solely those of the individual author(s) and contributor(s) and not of the publisher and/or the editor(s). This publisher and/or the editor(s) disclaim responsibility for any injury to people or property resulting from any ideas, methods, instructions or products referred to in the content.

---

© Copyright (2024): Author(s). The licensee is the journal publisher. This is an Open Access article distributed under the terms of the Creative Commons Attribution License (<http://creativecommons.org/licenses/by/4.0>), which permits unrestricted use, distribution, and reproduction in any medium, provided the original work is properly cited.

*Peer-review history:*  
The peer review history for this paper can be accessed here:  
<https://www.sdiarticle5.com/review-history/126678>